Vorne rechts



- ① pectoralis major
- ② coracobrachialis
- ③ subscapularis
- ⑫ serratus anterior
- ⑬ pectoralis minor
- ⑭ subclavius
- ⑮ biceps brachii
- ⑯ brachialis
- ⑰ brachioradialis
- ⑱ flexoren

hinten rechts



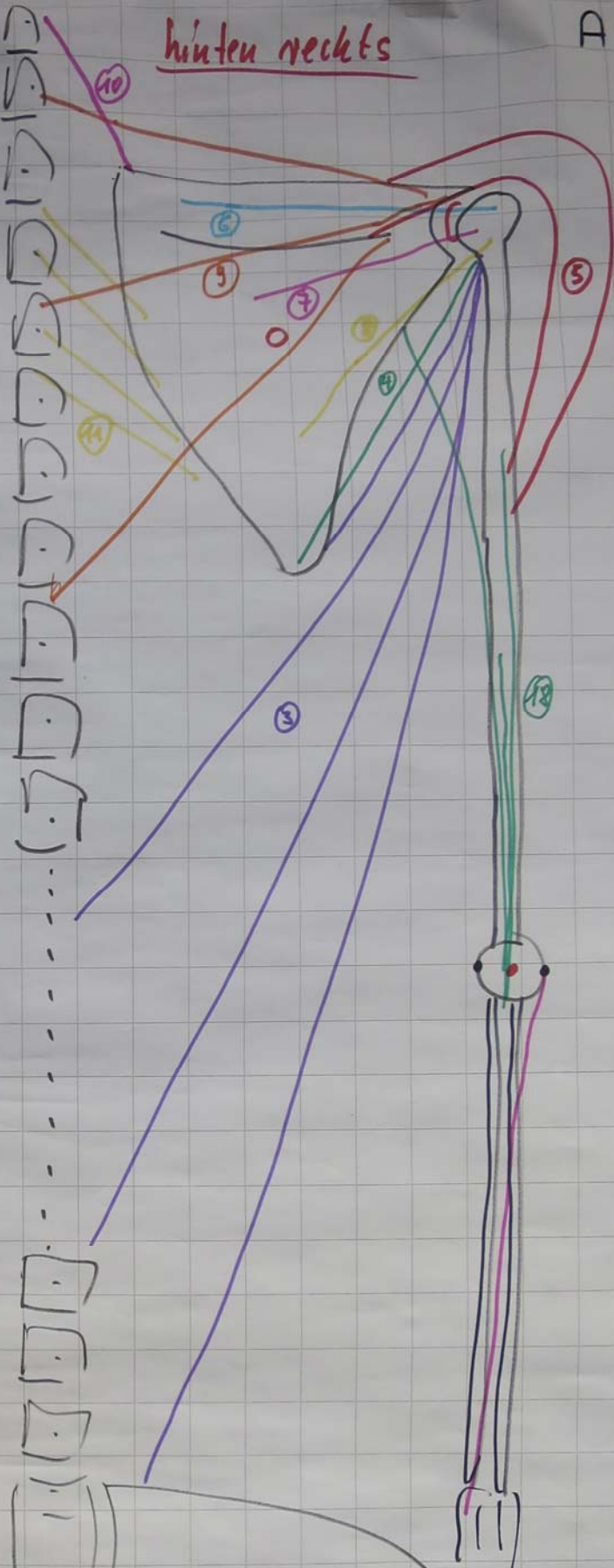

- ⑤ latissimus dorsi
- ④ teres major
- ⑤ deltoideus
- ⑥ supraspinatus
- ⑦ infraspinatus
- ⑧ teres minor
- ⑨ trapezius
- ⑩ levator scapulae
- ⑪ rhomboiden
- ⑫ triceps brachii
- ⑳ extensoren

Vorne rechts

hinten rechts



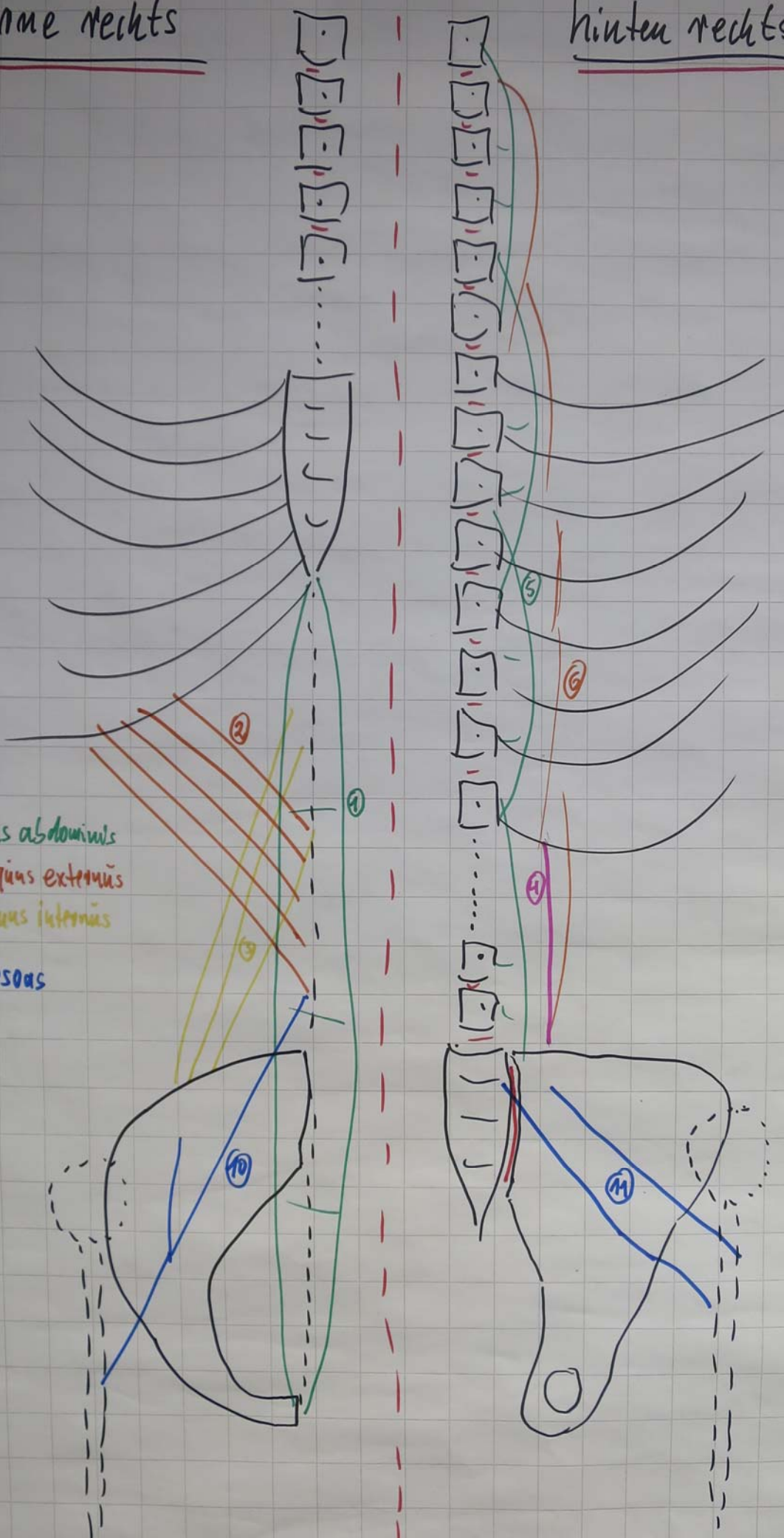

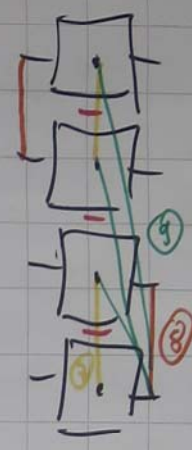

- ① rectus abdominis
- ② obliquus externus
- ③ obliquus internus
- ⑩ iliopsoas

- ④ quadratus lumborum
- ⑤ longissimus
- ⑥ iliocostalis
- ⑦ spinales system
- ⑧ transverses System
- ⑨ transversospinales System
- ⑪ gluteus maximus

voorste rechts

hinterste rechts

B



- ① iliopsoas
- ② rectus femoris
- ⑩a vastus lateralis
- ⑩b vastus intermedius
- ⑩c vastus medialis

- ⑪ pectineus
- ⑫ adductor brevis
- ⑬ adductor longus
- ⑭ adductor magnus
- ⑮ gracilis
- ⑯ sartorius
- ⑰ tibialis anterior
- ⑱ extensor hallucis
- ⑲ extensor digitorum

⑳ peroneus longus + brevis

- ③ gluteus maximus
- ④ semitendinosus
- ⑤ semimembranosus
- ⑥ biceps femoris
- ⑦ gluteus medius
- ⑧ gluteus minimus
- ⑨ tensor fascia latae
- ⑳ gastrocnemius
- ㉑ soleus

STA